# **Partial Hepatectomy**

## **Surgical Anatomy**

- ➤ The diaphragmatic surface (parietal surface) of the liver is convex and lies mainly in touch with the diaphragm.
- ➤ The visceral surface faces caudoventrally and to the left and contacts the stomach, duodenum, pancreas, and right kidney.
- ➤ The borders of the liver are normally sharp but appear more rounded in young animals and in those with infiltrated, congested, or scarred livers.
- ➤ The liver has two afferent blood supplies: a lowpressure portal system and a high pressure arterial system.

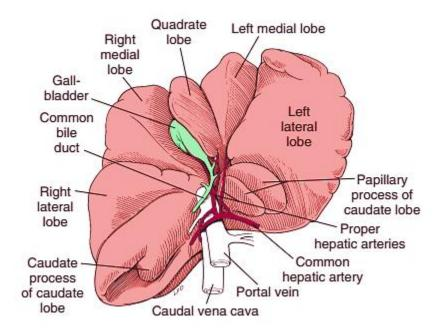

### **Indications**

- 1- Peripheral hepatic arteriovenous fistula.
- 2- focal neoplasia.
- 3- hepatic abscess.
- 4- hepatic trauma.
- 5- Biopsy.

## Surgical technique

➤ Determine the line of separation between normal hepatic parenchyma and that to be removed, and sharply incise the liver capsule along the selected site.

- ➤ Bluntly fracture the liver with the fingers or the blunt end of a Bard-Parker scalpel handle, and expose the parenchymal vessels.
- ➤ Ligate large vessels (hemoclips may be used), and electrocoagulate small bleeders encountered during the dissection.
- Excise the hepatic parenchyma distal to the ligatures or staples. Before closing the abdomen, make sure the raw surface of the liver is dry and free of hemorrhage.
- ➤ In small dogs and cats, several overlapping guillotine sutures may be placed along the entire line of demarcation.
- ➤ Be sure that the entire width of the hepatic parenchyma is included in the sutures. After tightening the sutures securely, use a sharp blade to cut the hepatic tissue distal to the ligature, allowing a stump of crushed tissue to remain with the ligature.

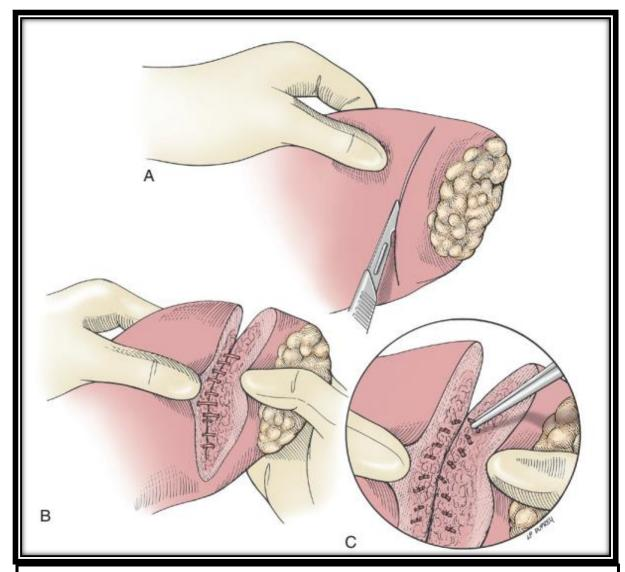

**A,** Determine the line of separation between normal hepatic parenchyma and that to be removed, and sharply incise the liver capsule along the selected site. **B,** Bluntly fracture the liver and expose the parenchymal vessels. **C,** Ligate large vessels and electrocoagulate small bleeders.

#### Postoperative care

1- Recovery from anesthesia should be monitored closely in animals with severe hepatic dysfunction.

- 2- Intravenous fluids should be provided until the patient is able to maintain hydration.
- 3- Blood glucose levels should be monitored; transient hypoglycemia is common after removal of large portions of the liver.
- 4- Hypophosphatemia may occur after lobectomy and may require supplementation of potassium phosphate in the IV fluids.
- 5- Antibiotics given during surgery should be continued for 2 to 3 days.
- 6- Analgesics (e.g., hydromorphone, butorphanol, buprenorphine) should be provided to patients after surgery.

#### **Complications**

- 1- The most common and serious complication of hepatic surgery is hemorrhage.
- 2- Bile peritonitis may occur if the gallbladder or bile ducts are inadvertently penetrated.
- 3- portal hypertension.
- 4- Hypophosphatemia.
- 5- Hypoalbuminemia.