



**Fig.** Equine infectious anaemia. Enlarged grey red liver showing lobular pattern and haemorrhage under the capsule.



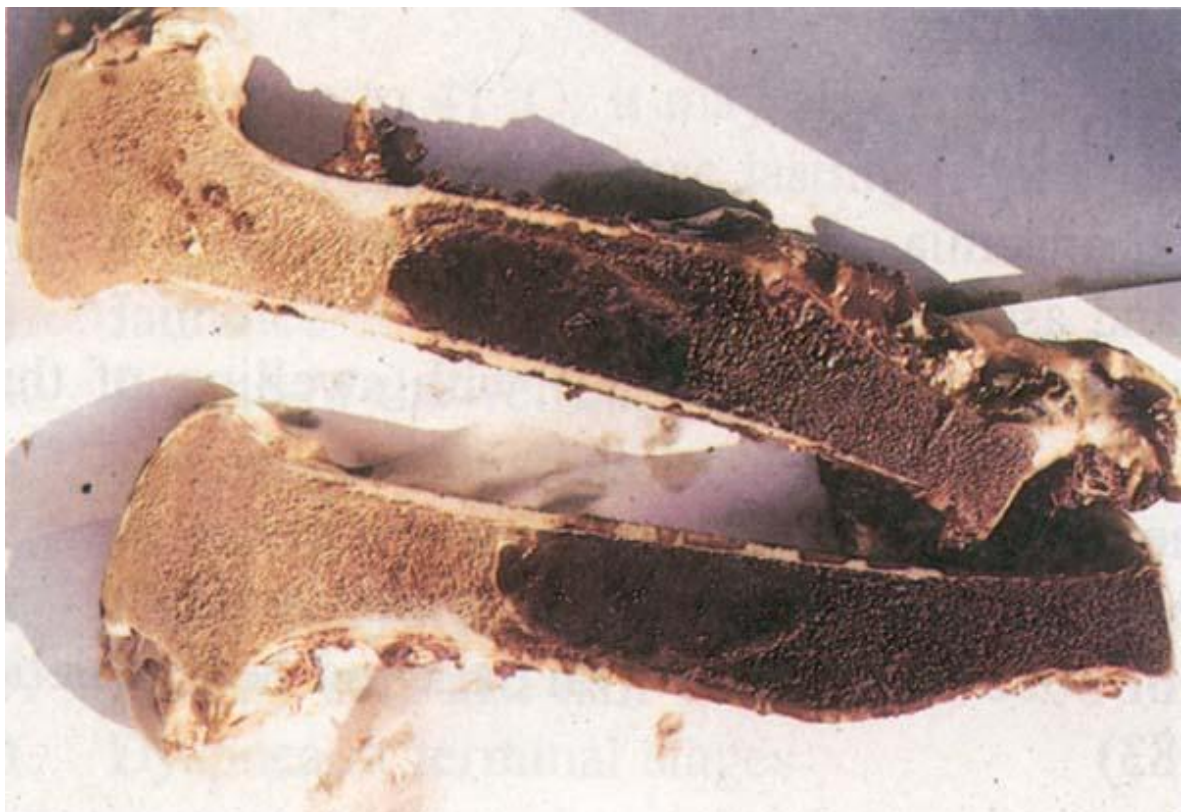

**Fig.:** Equine infectious anaemia. Replacement of bone marrow fat with dark red hemopoietic tissue (erythroid hyperplasia).



**Fig:** Strangles (Distemper). Hot painful abscesses of the lymph nodes of the throat.



Epizootic lymphangitis  
ulcerated nodular lesions on the cervical region due to  
*Histoplasma farciminosi*